

Abb. 230: OCT-Schnittbild: Choriorretinopathia centralis serosa (rot) (Quelle: Praxis Dr. Berret)

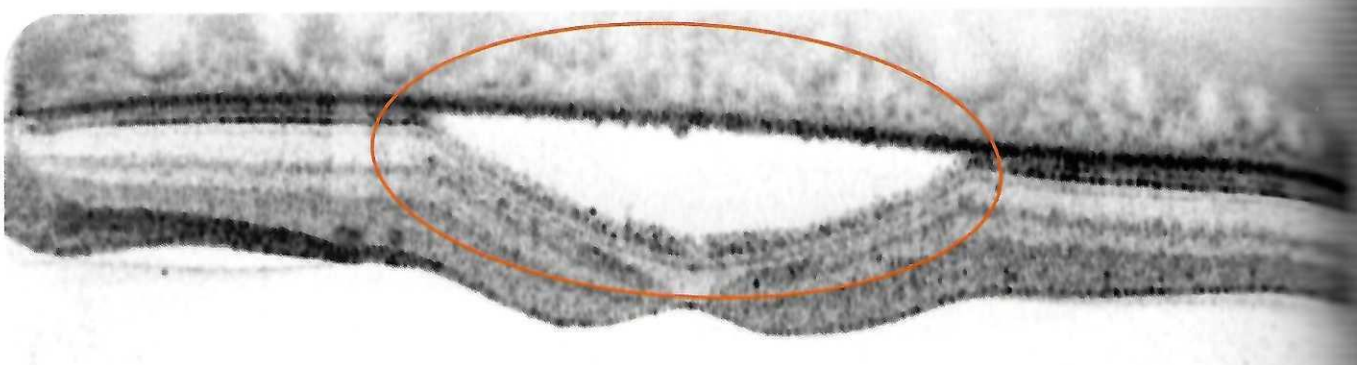

Abb. 229: OCT-Schnittbild (2/2): Choriorretinopathia centralis serosa (rot) (Quelle: Praxis Dr. Berret)

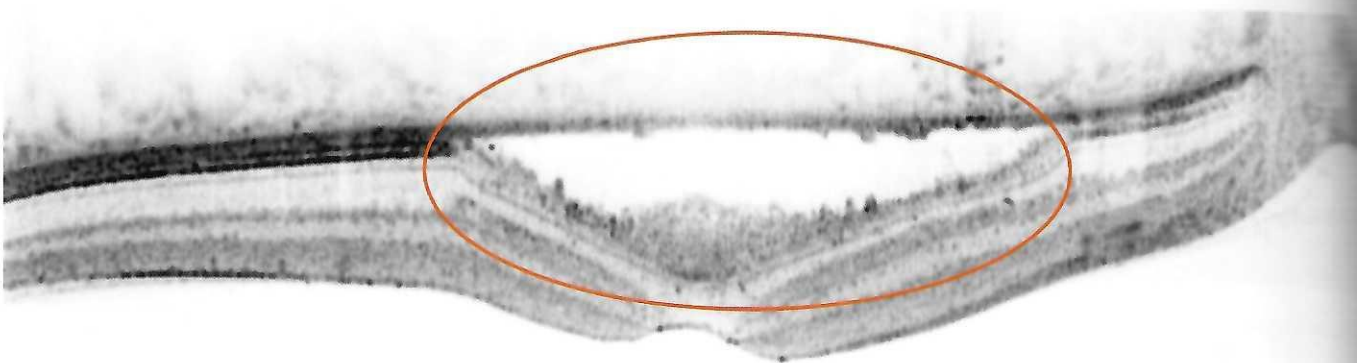

Abb. 228: Fundusbild (1/2): Choriorretinopathia centralis serosa (rot) (Quelle: Praxis Dr. Berret)

